Lymphomatoid Papulosis

Pearls



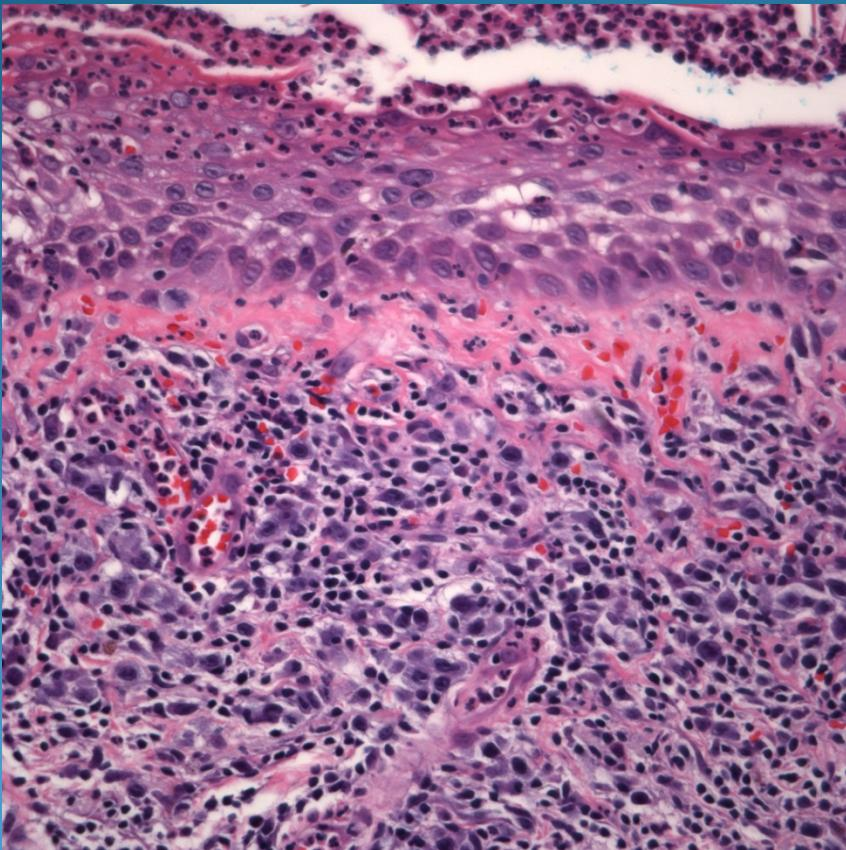

- Mixed inflammatory cell infiltrate interspersed with cytologically atypical cells
- Use IHC (CD30) to confirm
- If diffusely filled with CD30 positive cells, consider Primary Anaplastic Large Cell Lymphoma
- Correlate with clinical history and appearance